

Choroidal and Ganglion Cell Complex Thicknesses in Subjects with Type A Behavior Pattern: An Optical Coherence Tomography Study

Tipi Kişilik Yapısına Sahip Bireylerde Koroid ve Ganglion Hücre Kompleks Kalınlıkları: Optik Koherens Tomografi Çalışması

OCT Findings of Type A Behavior Pattern

Gülizar Demirok¹, Ahmet Gül², Erol Turaçlı¹, Sertaç Öztürk¹, Ahmet Şengün¹ ¹Eye Deparment, ²Psychiatric Clinic, Ufuk University, Faculty of Medicine, Dr Rıdvan Ege Hospital, Ankara, Turkey

Çalışma Türk Oftalmoloji Derneği 48. Ulusal Kongresinde poster olarak sunulmuştur.

Özet

Amaç: A tipi kişilik (ATK) yapısına sahip bireylerde spektral domain optik koherens tomografi (SD-OKT) ile koroid kalınlıkları (KK) ve ganglion hücre kompleks (GHK) kalınlıklarının değerlendirilmesi amaclandı. Gerec ve Yöntem: Otuzsekiz sağlıklı kontrolün 38 gözü ile 38 ATK hastasının 38 gözü çalışmaya alındı. Her katılımcıya SD-OKT çekimi öncesi kapsamlı oftalmik muayene yapıldı. Koroid kalınlıkları fovea merkezinde (subfoveal) ve foveaya 1500 μm temporalde (T1,T2,T3) ve nazalde (N1,N2,N3) 500 μm aralıklarla Enhanced Depth Imaging (EDI) modu ile manuel olarak ölçüldü. GHK kalınlıkları ise otomatik olarak minimum ve ortalama kalınlıklar seklinde değerlendirildi. Parametreler gruplar arasında kıyaslandı. Bulgular: ATK grubunda yaş ortalaması 38.7±13.8 yıl, kontrol grubunda yaş ortalaması 40.3±11.5 yıl idi. Gruplar arasında ortalama yaş, cinsiyet dağılımı, göziçi basınçları ve sferik ekivalanları açısından fark yoktu (p>0.05). Ortalama koroid kalınlıkları her 7 nokta için (subfoveal, N1, N2, N3, T1, T2, T3) ATK grubunda sırasıyla 325.4±45.1, 301.3±39.4, 284.6±35.2, 269.5±41.9, 293.2±40.7, 274.5±43.8, 260.5±44.3 μm idi. Kontrol grubunun KK ortalamaları ise sırasıyla 322.9±27.9, 301.8±33.2, 288.5±35.0, 278.1±33.4, 297.2±31.5, 285.1±33.0, 271.4±39.5 µm idi. Gruplar arasında her 7 nokta için KK ölçümleri arasında anlamlı fark yoktu (p>0.05). ATK grubunda GHK ortalaması ve minimum değerleri sırasıyla 82.2±5.3 μm ve 79.0±6.4 μm idi. Kontrol grubunun değerleri ise sırasıyla 86.3±7.2µm ve 83.5±6.0 µm idi. Gruplar arasında ortalama ve minimum GHK kalınlıkları açısından istatistiksel olarak anlamlı fark vardı (p>0.05). Tartışma: KK açısından gruplar arasında fark saptanmamasına rağmen; ortalama ve minimum GHK kalınlık değerleri A tipi kişilikli hastalarda kontrol grubuna göre istatistiksel olarak düşük bulunmuştur. ATK; ganglion hücre kalınlığında azalma ile birliktelik gösterebilir.

Anahtar Kelimeler

Koroid Kalınlığı; Ganglion Hücre Kompleksi; A Tipi Kişilik; EDI Mod SD-OKT

Abstract

Aim: To evaluate choroidal thickness (CT) and ganglion cell complex (GCC) thickness with spectral domain optical coherence tomography (SD-OCT) in subjects with type A behavior pattern (TABP). Material and Method: Thirtyeight eyes of 38 healthy controls and 38 eyes of 38 patients with TABP were enrolled. Each subject underwent a complete ophthalmic examination before SD-OCT images were obtained. Choroidal thicknesses were measured manually at the central of fovea (subfoveal) and 500 µm intervals up to 1500 µm temporal (T1, T2, T3) and nasal (N1, N2, N3) to the fovea with Enhanced Depth Imaging (EDI) mode. GCC thickness was evaluated automatically as the minimum and the average thicknesses. Parameters were compared between the groups. Results: The mean ages were 38.7±13.8 years in TABP group, and 40.3±11.5 years in control group. There were no significant differences in mean age, gender distribution, intraocular pressure and spherical equivalent between the groups (p>0.05). The mean (±SD) CT for each of the 7 points (subfoveal, N1, N2, N3, T1, T2, T3) in TABP group were 325.4±45.1, 301.3±39.4, 284.6±35.2, 269.5±41.9, 293.2±40.7, 274.5±43.8, 260.5±44.3 µm, respectively. CT values in control group were 322.9±27.9, 301.8±33.2, 288.5±35.0, 278.1±33.4, 297.2±31.5, 285.1±33.0, 271.4±39.5 μm, respectively. There was no significant differences in CT for all 7 points between the groups (p>0,05). The mean and minimum GCC thicknesses in TABP group were 82.2 \pm 5.3 µm and 79.0 \pm 6.4 µm, respectively. Corresponding values in control group were 86.3±7.2 µm and 83.5±6.0 µm, respectively. There were significant differences in mean and minimum GCC thicknesses between the groups (p>0.05). Discussion: Although no detectable difference between the groups in terms of CT, the mean and minimum GCC thickness values of TABP patients were statistically lower than control group. TABP may be accompanied with a decrease of ganglion cell thickness

Keywords

Choroidal Thickness, Ganglion Cell Complex, Type A Behavior Pattern, EDI Mode SD-OCT

 DOI: 10.4328/JCAM.3253
 Received: 21.01.2015
 Accepted: 08.02.2015
 Printed: 01.11.2016
 J Clin Anal Med 2016;7(6): 763-6

 Corresponding Author: Gülizar Demirok, Kızılırmak Street. 1425. Avenue. Hayat Sebla Apartment Number 30/37, Çukurambar, Ankara, Turkey.
 T.: +90 3122044000 F.: +90 3122041212 E-Mail address: gsoyugelen@yahoo.com

Introduction

The Type A and Type B personality theory describes two common, contrasting personality types ¬-the high-strung Type A and the easy-going Type B- as patterns of behavior that could either raise or lower, respectively, one's chances of developing coronary heart disease [1]. Since researchers started studying type A behavior pattern (TABP) over 50 years ago, it has become an important topic due to its effects on human health. The negative effects such as hypertension, heart disease, job stress and social isolation of TABP have been revealed by several studies [2,3]. However it's not understood exactly which traits constitute TABP or how these traits impact health even today. In addition, studies have found that people with TABP who are under a great deal of stress are more likely to develop central serous chorioretinopathy (CSC) which is a bullous elevation of the retina secondary to the accumulation of sub-retinal serous fluid [4]. The choroid has been shown to be abnormally thick in CSC and increased thickness was likely because of the choroidal vascular dilatation [5]. There is no study evaluating the choroidal thickness (CT) in TABP, which is a risk factor for CSC, in the published literature.

Bubella et al. [6] found that the prevalence of TABP subjects proved to be extremely high (64%) in their open-angle glaucoma (OAG) patients. Subjects with TABP presented a higher level of perimetric damage and greater intraocular pressure fluctuations in tonometric curve. They suggested a role of TABP played by stress in the pathogenesis and evolution of OAG.. Also Padhy et al. [7] recently reported that the damage of ganglion cell complex (GCC) may be detected with optical coherence tomography before the occurrence of visual field defect in glaucoma. In our study, we aimed to assess and compare the thicknesses of central fovea, choroidea and ganglion cell complex between TABP and healthy individuals, in order to find out if there is an alteration in eyes of subjects with TABP before development of diseases such as glaucoma and CSC.

Material And Method

This prospective, comparative study was approved by the Ethical Review Committee of Ufuk University and adhered to the provisions of the Declaration of Helsinki for research involving human subjects. Written informed consent was obtained from all the participants involved in the study. One eye of patients with TABP and healthy subjects were included in the study. Eligibility criteria for both groups were as follows: 18 years of age or older, eyes considered as normal after detailed examination with biomicroscopy, funduscopy and optical coherence tomography (OCT). Exclusion criteria for both groups included eyes with known ocular diseases such as glaucoma, uveitis, diabetic retinopathy, history of previous surgery or injection; eyes with refractive errors of 6 D or more as spherical equivalent.

Subjects with TABP were referred from psychiatry clinic after psychological tests were performed and validated by the same physician (AG). Clinical findings were used to determine the disease and ERCTA-an interview scale was used to confirm the diagnosis [8]. Normal subjects were asked the questions (in our language) of type A/B personality questionnare (version modified by Jenkins Activity Survey) in ophthalmology department to eliminate an undiagnosed TABP. All eyes underwent a thorough ophthalmic evaluation, including slit-lamp biomicroscopy, fundus examination. OCT (Cirrus OCT,Carl Zeiss Meditec, Inc., Dublin,CA) measurements were performed at the same time period (morning from 9 am to 11 am) to avoid the diurnal variation of CT measurement. The protocol of HD 5 Line Raster scan with Enhanced Depth Imaging (EDI) mode was used to evaluate the choroid. This protocol consisted of 6-mm parallel lines with 1024 A-scans/B-scans and averaging 5 B-scans per image. CT values were measured by two observers who were blind to each other. The correlation of CT values obtained from observer 1 and observer 2 was evaluated.

Subfoveal CT was determined from the outer edge of the hyperreflective RPE to inner

sclera centered on the fovea by the observer manually (Figure 1). CT was measured at 500 μ m intervals up to 1500 μ m tempo-

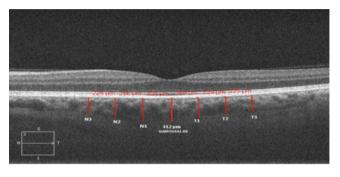

Figure 1.Choroidal thickness measurement in optical coherence tomography, central measurement was considered as subfoveal, consecutive mesurements were considered as N1, N2, N3, T1,T2,T3 at intervals of 500 μ m.

ral and nasal to the foveola, so measurements were taken from a total of 7 points. As the central measurement was considered as subfoveal, consecutive measurements were considered as N1, N2, N3 for the nasal and T1, T2, T3 for temporal points located at 500 μ m, 1000 μ m, 1500 μ m away from the fovea respectively. For both groups, the eye with the best visualization of the border between the choroid and sclera, the choroidal-scleral interface (CSI), was used.

Macula 200X200 acquisition protocol was used to view the macula and the ganglion cell analysis (GCA) algorithm (Cirrus OCT, Carl Zeiss Meditec, Inc., Dublin,CA) was used to detect the macular ganglion cell-inner plexiform layer (GCIPL) thickness. The average and minimum GCIPL values were used for analysis.

Statistical analysis

All statistical analyses were performed with SPSS (Statistical Package for Social Sciences) 17 for Windows. The values are presented as mean±SD. Kolmogorov-Smirnov test was used for the determine the normal distribution. Parametric Student-t test was used for comparison variables. For all tests, p<0.05 was considered to be significant.

Results

One eye of 38 TABP patients and 38 normal subjects, serving as the control group, were included in this study. The mean ages of the TABP patients and the healthy control group were 38.7 ± 13.8 (mean \pm SD) and 40.3 ± 11.5 (mean \pm SD) years, respectively. Gender distribution was as follows: 26 (68.4%) men and 12 (31.6%) women in TABP group, 22 (57.9%) men and 16 (42.1%) women

in control group. The mean spherical equivalent refractive errors were -0.76 ± 3.2 diopters in TABP group and -1.05 ± 2.2 diopters in the control group. The mean ocular pressures were 17.1 ± 2.2 mmHg in the TABP group and 16.5 ± 2.5 mmHg in the control group. There were no significant differences in mean age, sex distribution, ocular pressure or refractive errors between the groups . The mean central foveal thicknesses (CFT) were 250.4 ± 22.8 µm and 251.1 ± 20.6 µm, respectively. No difference was found between the groups for CFT (p=0.871).

The mean (\pm SD) CT of the 7 points calculated in TABP group and control group were shown on Table 1, and there were no significant differences in CT for all 7 points between the groups (p>0,05).

The choroid was thickest underneath the fovea and thickness

Table 1. Mean Choroidal Thicknesses at each of the 7 locations in TABP and Control Group

Choroidal Thickness	TABP Group mean±SD	Control Group mean±SD	P values
Subfoveal CT (µm)	325.4±45.1	322.9±27.9	0.772
N1 (μm)	301.3±39.4	301.8±33.2	0.953
N2 (µm)	284.6±35.2	288.5±35.0	0.633
N3 (µm)	269.5±41.9	278.1±33.4	0.331
T1 (μm)	293.2±40.7	297.2±31.5	0.632
T2 (µm)	274.5±43.8	285.1±33.0	0.241
T3 (μm)	260.5±44.3	271.4±39.5	0.262

CT, Choroidal thickness; N1, 500 μm nasal to fovea; N2, 1000 μm nasal to fovea; N3, 1500 μm nasal to fovea; T1, 500 μm temporal to fovea; T2, 1000 μm nasal to fovea; T3, 1500 μm temporal to fovea; TABP, Type A behavior pattern

was gradually decreased with distance from the foveola in both groups. CT was correlated with age in all participants for each of the seven locations (subfoveal,N1,N2,N3,T1,T2,T3) (p<0.05). Subfoveal choroidal thickness had a moderate negative correlation with age (r=-0,56; p= 0,023). Other regions showed weaker negative correlation.

The mean and minimum GCC thicknesses in TABP group were 82.2 \pm 5.3 µm and 79.0 \pm 6.4 µm, respectively. Corresponding values in control group were 86.3 \pm 7.2 µm and 83.5 \pm 6.0 µm, respectively. There were a significant differences in mean and minimum GCC thicknesses between the two groups (p<0,05) (Figure 2).

The mean and minimum GCC thicknesses were not correlated with age, gender and ocular pressure in both groups. There was no significant correlation between GCC thickness and CT for all calculated points in both groups.

Discussion

Type A behavior pattern is characterized by extremes of competitiveness and impatience, a chronic sense of urgency, aggressive drive, and easily evoked hostility [9]. Evidence from laboratory studies has largely supported the hypothesized physiological hyper-reactivity of Type A individuals and the results showed that type A individuals tend to exhibit high anxiety and stress levels [10,11]. Extra stress adversely affects human health and lifesyle and the link between the TABP and some diseases such as hypertension, coronary heart disease and CSC was confirmed with several studies [4,12,13,14].

The pathogenesis of CSC is still partly understood, however nu-

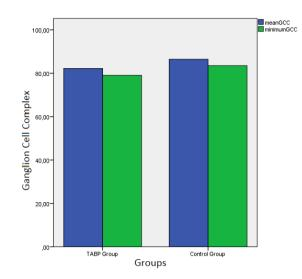

Figure 2. GCC thickness comparison between the groups

merous hypotheses have been suggested and the choroidal vascular hyperpermeability was emphasized to be the major explanation [15]. It was found that the choroidal thickness increased in CSC patients and decreased as a treatment response to photodynamic therapy [16,17,18,19]. Therefore, evaluating the choroidal structures is critical for understanding the abnormalities associated with CSC. Based on the relationship between the CSC and TABP, we examined the choroidal thickness in type A individuals. In our study there was no difference between the groups in terms of choroidal thickness. This finding led us to think that choroidal thickneing, as seen by OCT in CSC patients, may be observed after the development of the disease. Increase in choroidal thickness associated with CSC may be a consequence of the choroidal hyperpermeability rather than an etiological factor.

We found that the choroid becomes thinner as the distance from the fovea increases both in controls and in patients with TABP. This data confirms recently published studies showing the same thickness pattern using different SD-OCTs [20,21,22]. Additionally, we found that the choroidal thickness decreased with increased age in both groups. Similarly, Manjunath et al. [21] noted a negative correlation between the CT and age in normal eyes, suggesting that progressive choroidal thinning has been occured over time. Also, Vujosevic et al. [23] found a significant decrease of CT with increasing age of patients both with diabetes and in their control group.

Stress may lead to an increased of catecholamine secretion, consequential vasoconstriction and increase in vascular resistance trigger a rise in blood pressure level. Since catecholamine receptors exist within the ophthalmic artery, vasoconstriction may lead to an adverse effect in blood supply of the optic nerve in TABP. Bubella et al. [6] have observed that the subjects who have type A behavior showed more significant involvement in visual field (VF) compared to subjects who don't have TABP in a group of open-angle glaucoma patients. Glaucoma is characterized by optic nerve head cupping and associated VF loss, however the underlying disease is ganglion cell loss [24]. VF defects may not be observed in the early stages of the disease as it has been found that approximately 40% loss of nerve fiber layer oc-

cur before detectable VF defects emerge [25]. Nowadays these changes can be detected with SD-OCT at earlier stages. In our study, GCC thickness was lower in TABP patients than in control group. TABP, which is an accepted risk factor for CSC may be also associated with a reduction of ganglion cell layer. Similarly Bubella et al. have reported that mean TSNIT (temporal, superior, nasal, inferior, temporal) was lower in subjects with type A personality compared to patients with type B personality. We think that our data about ganglion cell layer thinning in TABP may contribute to the findings of Bubella et al. in terms of lower nerve fiber layer thickness. The presence of this personality disorder may be questioned in patients with glaucoma especially in whom ganglion cell damage has been demonstrated despite treatment. We think that the treatment of accompanying TABP may have a positive influence in the course of glaucoma possibly due to reduced negative effects of stress on optic nerve head and retinal microcirculation. At the same time our study shows that TABP may adversely affect the retinal ganglion cell layer thickness in healthy eyes with an unknown pathophysiology probably thorough vascular factor such as hypertension, atherosclerosis and nutrition of the optic nerve.

The limitations of the current study are; there was no automated software generally available for measurements for choroidal thickness and the sample size of each group was small. However, there was a good interobserver correlation in manual measurements. Further studies with larger groups are needed to explore the possible effect of TABP on the eye.

Çıkar Çakışması ve Finansman Beyanı

Bu çalışmada çıkar çakışması ve finansman destek alındığı beyan edilmemiştir.

References

1. Friedman M. Type A Behavior: Its Diagnosis and Treatment. In: Thomas PG, editor. An overview of Types A and B Behavior. Newyork: Plenum Press; 1996.p.3-25. 2. Gohar J, Haque A, Namawar A, Jamil M. " Personality traits and heart disease in the Middle East". Is there a link?. Am J Cardiovasc Dis 2013;3(3):163-9.

3. Holmes SD, Krantz DS, Rogers H, Gottdiener J, Contrada RJ. Mental stress and coronary artery disease: a multidisciplinary guide. Prog Cardiovasc Dis 2006;49(2):106-22.

4. Yanuzzi LA. Type A behaviour and central serous chorioretinopathy. Retina 1987;7(2):111-31.

5. Kuroda S, Ikuno Y, Yasuno Y, Nakai K, Usui S, Sawa M, et al. Choroidal thickness in central serous chorioretinopathy. Retina 2013;33(2):302-8.

6. Bubella RM, Bubella DM, Cillino S. Type A behavior pattern: Is it a risk factor for open-angle chronic glaucoma?. J Glaucoma 2014;23(4):199-201.

7. Padhy D, Rao A. Macular ganglion cell/inner plexiform layer measurements by spectral domain optical coherence tomography for detection of early glaucoma and comparison to retinal nevre fiber layer measurements. Am J Ophthalmol 2014;158(1):211.

8. Sutil CR, Corbacho PG, Arias RM, Alvarez MG, Requero EP. Type A behavior with Ercta scale in normal subjects and coronary patients. Psychology in Spain 1998;2(1):43-7.

9. Chesney MA, Rosenman R. Type A behavior in the work setting. In: Cooper CL, Payne R, editors. Current Concerns in Occupational Stress. Newyork: Wiley; 1980.p.187-212

10. Houston BK. Psychophysiological responsivity and the Type A behavior pattern. J Res Personel 1983;17(1):22-39.

11. Harbin TJ. The relationship between the Type A behavior pattern and physiological responsivity: A quantitative review. Psychophysiology 1989;26(1):110-9. 12. Grossarth R, Eysenck HJ. Personality, stres and disease: Description and validation of a new inventory. Psychological Reports 1990;66(2):355-73.

13. Haynes SG, Levine S, Scotch N, Feinleib M, Kannel WB. The relationship of psychosocial factors to coronary heart disease in the Framingham study I. Methods and risk factors. Am J Epidemiol 1978;107(5):362-83.

14. Matthews KA. Psychological perspectives on the type A behavior pattern. Psychological Bulletin 1982;91(2):293-323.

15. Nicholson B, Noble J, Forooghian F, Meyerle C. Central serous chorioretinopathy: update on pathophysiology and treatment. Surv Ophthalmol 2013;58(2):103-

26.

16. Imamura Y, Fujiwara T, Margolis R, Spaide RF. Enhanced depth imaging optical coherence tomography of the choroid in central serous chorioretinopathy. Retina 2009;29(10):1469-73.

17. Maruko I, lida T, Sugano Y, Ojima A, Ogasawara M, Spaide RF. Subfoveal choroidal thickness after treatment of central serous chorioretinopathy. Ophthalmology 2010;117(9):1792-9.

18. Maruko I, lida T, Sugano Y, Furuta M, Sekiryu T. One-year choroidal thickness results after photodynamic therapy for central serous chorioretinopathy. Retina 2011;31(9):1921-7.

19. Maruko I, lida T, Sugano Y, Ojima A, Sekiryu T. Subfoveal choroidal thickness in fellow eyes of patients with central serous chorioretinopathy. Retina 2011;31(8):1603-8.

20. Margolis R, Spaide RF. A pilot study of enhanced depth imaging optical coherence tomography of the choroid in normal eyes. Am J Ophthalmol 2009;147(5):811-5.

21. Manjunath V, Taha M, Fujimoto JG, Duker JS. Choroidal thickness in normal eyes measured using Cirrus HD optical coherence tomography. Am J Ophthalmol 2010;150(3):325-9.

22. Regatieri CV, Branchini L, Fujimoto JG, Duker JS. Choroidal imaging using spectral-domain optical coherence tomography. Retina 2012;32(5):865-76.

23. Vujosevic S, Martini F, Cavarzeran F, Pilotto E, Midena E. Macular and peripapillary choroidal thickness in diabetic patients. Retina 2012;32(9):1781-90.

24. Sommer A, Miller NR, Pollack I, Maumenee AE, George T. The nerve fiber layer in the diagnosis of glaucoma. Arch Ophthalmol 1977;95(12):2149-56.

25. Sommer A, Katz J, Quinley HA, Miller NR, Robin AL, Richter RC, et al. Clinically detectable nerve fiber atrophy precedes the onset of glaucomatous field loss. Arch Ophthalmol 1991;109(1):77-83.

How to cite this article:

Demirok G, Gül A, Turaçlı E, Öztürk S, Şengün A. Choroidal and Ganglion Cell Complex Thicknesses in Subjects with Type A Behavior Pattern: An Optical Coherence Tomography Study. J Clin Anal Med 2016;7(6): 763-6.